

Case History 3 - PAD Plus in Periodontics (1)

Dr Tobias Wieser

Long-term treatment of bridge abutment with deep pocket on one abutment.



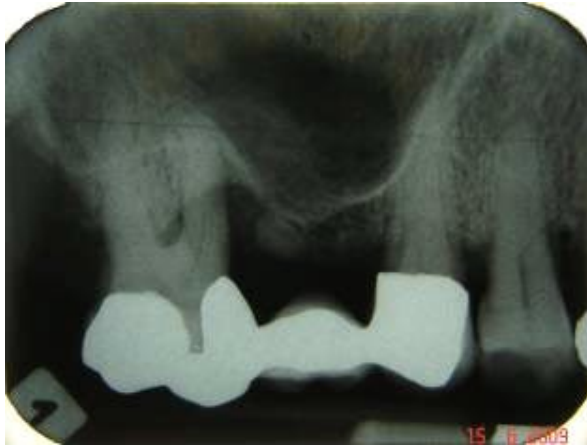

Radiograph showing deep pocket on mesial aspect of 17 prior to treatment (06.06.07)



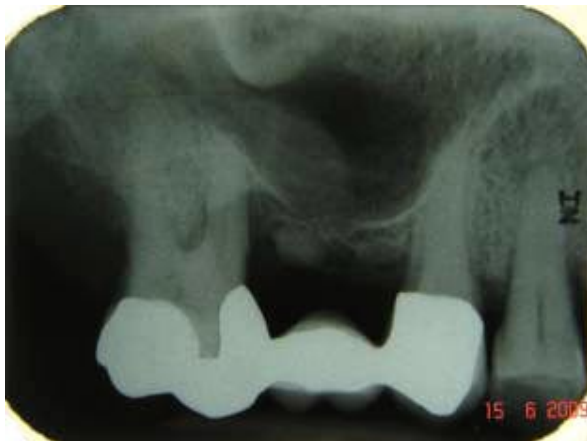

Radiograph following treatment with PAD and the use of Emdogain for bone regeneration (18.01.08)



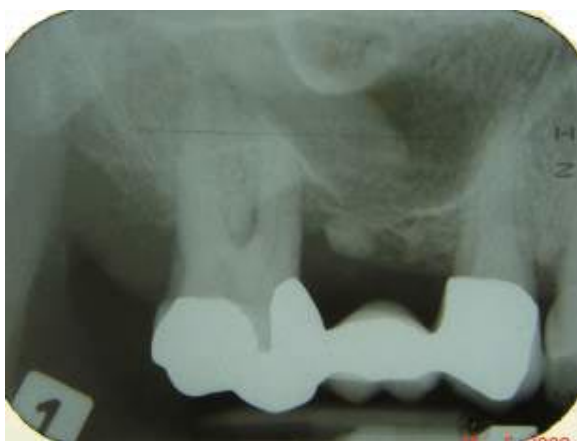

Radiograph at follow up 15 months later showing maintenance of tooth support 23.03.09